

505894

READING  
ROOM

# Journal of Clinical Pathology

*The Journal of the Association of Clinical Pathologists*

Vol. 26, No. 5, May 1973



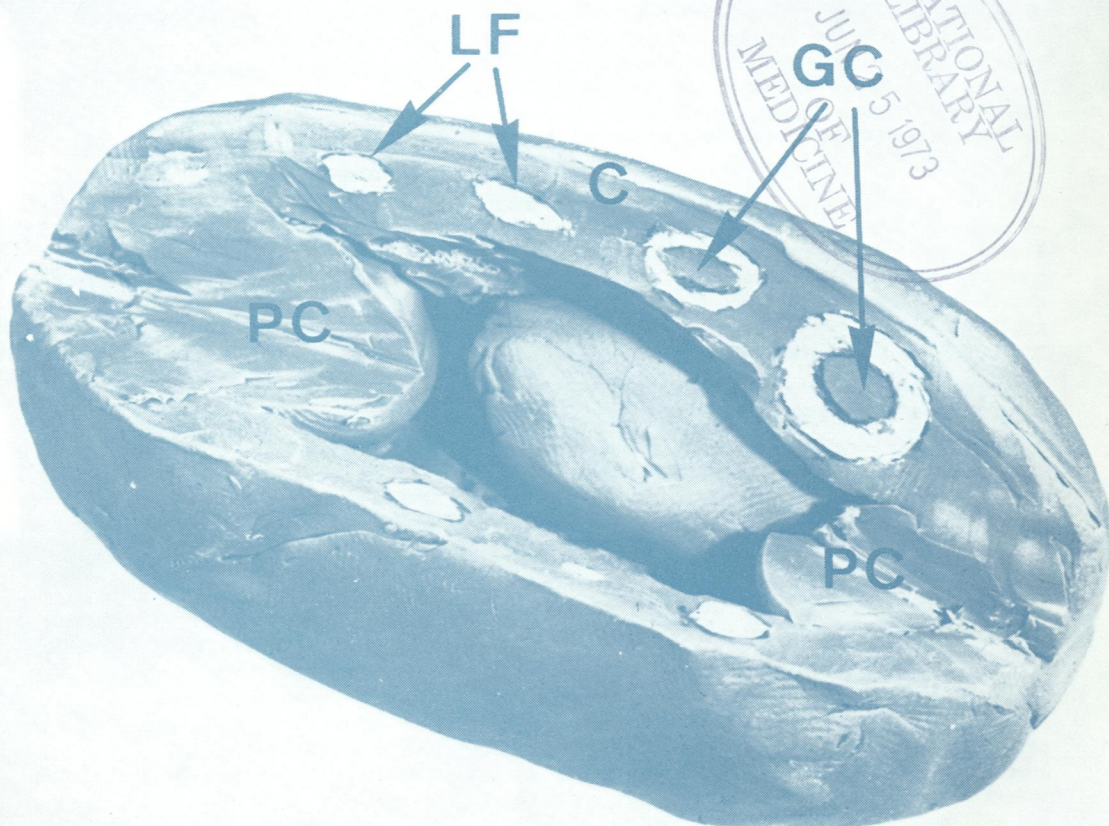

Diagrammatic three-dimensional model of a lymph node (J. Oort) showing the cortical area (C), the lymphoid follicles (LF), and the germinal centres (GC). The medulla is shown in this model. See Fig. 16, p. 324.