Journal of Clinical Pathology

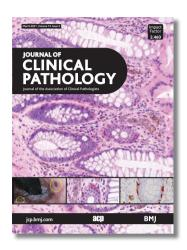

Cover legend: Blue naevi of the gastrointestinal tract.



Contents

Gene of the month

- **137** Gene of the month: *TLE 1*
- K Pinto, R Chetty

Viewpoint

141 Should we integrate viscoelastic assays with standard coagulation screening? N Visweshwar, M Jaglal, A Patel, D Laber, L Sokol

Review

144 Clinical pathology resident education during the COVID-19 pandemic L. Senzel, T. Ahmed, R. Batiste

Original research

149 Prolonging fixation time of an alternative fixative to formalin for dermatological samples using standard laboratory protocols *J Smith, C S A A Faria, C C Qvist, L C Melchior,*

T Lauridsen

157 Novel frameshift variant (c.409dupG) in *SLC25A38* is a common cause of congenital sideroblastic anaemia in the Indian subcontinent

N Ravindra, R Athiyarath, E S, S S, U Kulkarni, F N A, A Korula, R V Shaji, B George, E S Edison

- **163** Service evaluation of faecal immunochemical testing introduced for use in North East London for patients at low risk of colorectal cancer *R M Ayling, M Machesney*
- **167** Clinicopathological study of blue nevi of the gastrointestinal (GI) tract: first case series NAssarzadegan, K Salimian, D Hutchings, A L Windon, L Voltaggio, E A Montgomery
- **171** Xp11 translocation renal cell carcinoma with morphological features mimicking multilocular cystic renal neoplasm of low malignant potential: a series of six cases with molecular analysis *Y Song, X Yin, Q Xia, L Zheng, J Yao, H Zeng, L Nie, J Gong, Q Zhou, N Chen*
- 177 Introduction of postmortem CT increases the postmortem examination rate without negatively impacting the rate of traditional autopsy in daily practice: an implementation study

M G Mentink, F C H Bakers, C Mihl, M J Lahaye, R J M W Rennenberg, B G H Latten, B Kubat, P A M Hofman

March 2021 Volume 74 Issue 3

182 Mutation spectrum and erythrocyte indices characterisation of α-thalassaemia and β-thalassaemia in Sichuan women in China: a thalassaemia screening survey of 42 155 women
Plic X Han, LMa, D Xana

B Li, X Han, J Ma, D Yang

Short reports

190

194

187 Cancer diagnostic rates during the 2020 'lockdown', due to COVID-19 pandemic, compared with the 2018–2019: an audit study from cellular pathology *L De Vincentiis, R A Carr, M P Mariani, G Ferrara*

Association of PTP4A3 expression and tumour size in

functioning pituitary adenoma: a descriptive study G D Moyano Crespo, L A Cecenarro, P Perez, C Guido, L d V Sosa, C Berhard, L R Aballay, S Gutiérrez, J P Petiti, A Torres, J Mukdsi

Next-generation sequencing demonstrates the rarity of short kinase variants specific to quadruple wildtype gastrointestinal stromal tumours NACS Wong, OT Giger, R ten Hoopen, R T Casey,

N A C S Wong, O I Giger, R ten Hoopen, R I Casey K Russell, C Faulkner

- 198 Why is the novel Hb Miguel Servet visualised by CE-HPLC newborn and not by the CE-HPLC β-thalassaemia programme?
 V Recasens, Á Montañés, C Rodríguez-Vigil, Y González, G Hernández de Abajo, J M Nieto,
 - B González Fernández, F-A González-Fernández,

A Villegas, C Benavente, P Ropero

PostScript

202 Choosing wisely during the COVID-19 pandemic: optimising outpatient cancer care while conserving resources with a new algorithm to report automated ANC results

M Fenelus, T Graham, R Golden, J L Bautista, R J So, N Plante, E I B Peerschke

Electronic pages

e5

- e4 Serendipitous discovery in a fistula-in-ano A M Fernandes, S Narayanaswamy, S A Pai
 - Unusual skin tumour with a large cystic component A Ishikawa, K Kuraoka, J Zaiisu, A Saito, S Fujimoto, T Uemura, K Taniyama

J Clin Pathol: first published as on 1 March 2021. Downloaded from http://jcp.bmj.com/ on April 27, 2024 by guest. Protected by copyright



