

Journal of Clinical Pathology

The Journal of the Association of Clinical Pathologists

Vol. 28, No. 1, January 1975

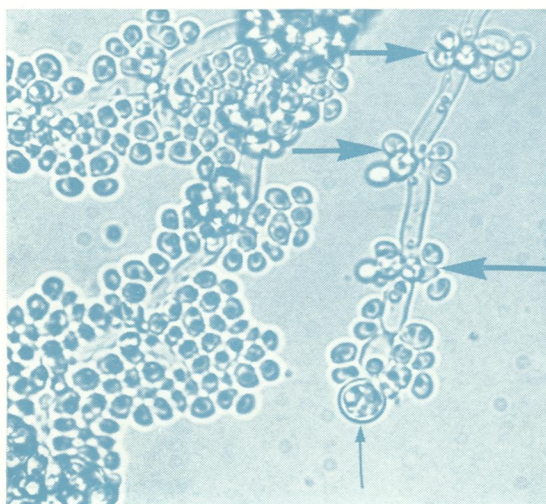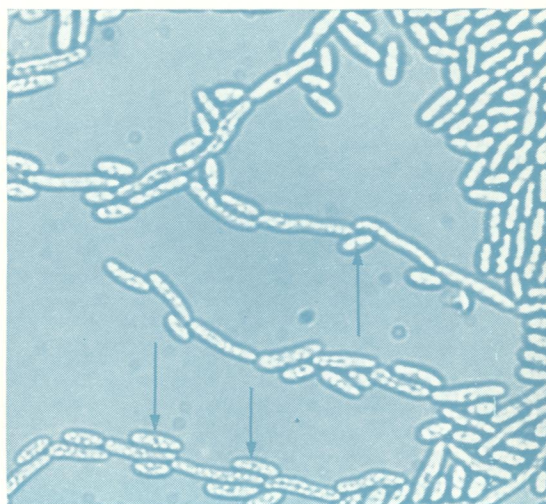

Left *Pseudohyphae* *C. albicans* on 0.1% glucose agar showing clusters of blastospores (large arrows); and a terminal chlamydospore (small arrow); right *Pseudohyphae* of *C. pseudotropicalis* on 0.1% glucose agar consist of lines of elongated cells with ovoid blastospores (arrows) lying alongside. See figs 4 and 6, page 21.