

Contents



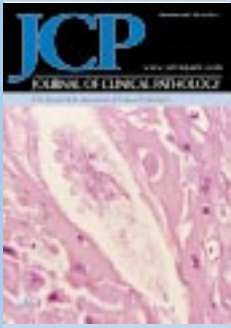

Cover image: An adult *Demodex folliculorum hominis* mite characteristically occupying a hair follicle in a biopsy of facial skin. Four of its eight short legs are readily seen along its left flank, together with head, thorax, body, and tail. Haematoxylin and eosin stained. Courtesy of Dr A Warfield, Birmingham Heartlands Hospital, UK

Reviews

- 801** Apoptosis in myocardial ischaemia and infarction *P A J Krijnen, R Nijmeijer, C J L M Meijer, C A Visser, C E Hack, H W M Niessen*
- 812** British Andrology Society guidelines for the assessment of post vasectomy semen samples (2002) *P Hancock, E McLaughlin, for the British Andrology Society*

Original articles

- 817** Imaging bacterial infection with ^{99m}Tc-ciprofloxacin (Infecton) *K E Britton, D W Wareham, S S Das, K K Solanki, H Amaral, A Bhatnagar, A H S Katamihardja, J Malamitsi, H M Moustafa, V E Soroa, F X Sundram, A K Padhy*
- 824** DNA fingerprinting analysis of coagulase negative staphylococci implicated in catheter related bloodstream infections *B M Dobbins, P Kite, A Kindon, M J McMahon, M H Wilcox*
- 829** Comparison of the expression of p53, p21, Bax and the induction of apoptosis between patients with basal cell carcinoma and normal controls in response to ultraviolet irradiation *M Murphy, M J E M F Mabruk, P Lenane, A Liew, P McCann, A Buckley, C O Flatharta, D Hevey, P Billet, W Robertson, S Javed, M Leader, E Kay, G M Murphy*
- 834** Specific p53 immunostaining patterns are associated with smoking habits in patients with oral squamous cell carcinomas *I Cruz, P J F Sniijders, V Van Houten, M Vosjan, I Van der Waal, C J L M Meijer*
- 841** The clinical relevance of an isolated increase in the number of circulating hyperchromic red blood cells *A M Conway, A J Vora, R F Hinchliffe*
- 845** A randomised controlled trial of patient self management of oral anticoagulation treatment compared with primary care management *D A Fitzmaurice, E T Murray, K M Gee, T F Allan, F D R Hobbs*

- 850** Proactive management of histopathology workloads: analysis of the UK Royal College of Pathologists' recommendations on specimens of limited or no clinical value on the workload of a teaching hospital gastrointestinal pathology service *S S Cross, J L Stone*
- 853** Frequent expression of smooth muscle markers in malignant fibrous histiocytoma of bone *T Ueda, N Araki, M Mano, A Myoui, S Joyama, S Ishiguro, H Yamamura, K Takahashi, I Kudawara, H Yoshikawa*

Short reports

- 859** Specificity of the commonly used enzymatic assay for plasma cholesterol determination *M H Moghadasian, J J Frohlich, C H Scudamore*
- 862** Chronic neutrophilic leukaemia: 14 new cases of an uncommon myeloproliferative disease *J Böhm, H E Schaefer*
- 865** A reliable method for total RNA extraction from frozen human bone marrow samples taken at diagnosis of acute leukaemia *D Barbaric, L Dalla-Pozza, J A Byrne*

Case report

- 868** Anaplastic lymphoma kinase (ALK) protein expressing lymphoma after liver transplantation: case report and literature review *V Costes-Martineau, C Delfour, S Oblad, L Lamant, G-P Pageaux, P Baldet, P Blanc, G Delsol*

Letters to JCP

- 872** Atypical (bizarre) leiomyoma of the nasal cavity with prominent myxoid change *A Vincenzi, G Rossi, D Monzani, L Longo, F Rivasi*

PostScript

- 876** Correspondence

NEW
ONLINE
SUBMISSION
GO TO
WEBSITE
TO SUBMIT YOUR
MANUSCRIPT

www.jclinpath.com