

Journal of Clinical Pathology



Cover legend: Angiomatoid fibrous histiocytoma with marked nuclear pleomorphism and hyperchromasia. From Kao *et al.*, page 213.

Receive regular table of contents by email.
Register using this QR code.



This article has been chosen by the Editor to be of special interest or importance and is freely available online.



This article has been made freely available online under the BMJ Journals Open Access scheme. See <http://jcp.bmj.com/site/about/guidelines.xhtml#open>

C O P E COMMITTEE ON PUBLICATION ETHICS

This journal is a member of and subscribes to the principles of the Committee on Publication Ethics
<http://publicationethics.org/>

equator network



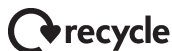

When you have finished with this please recycle it

Contents

Review

- 193** Mucinous tumours of appendix and ovary: an overview and evaluation of current practice
M Rouzbahman, R Chetty

Original articles

- 198** miR-181a is associated with poor clinical outcome in patients with colorectal cancer treated with EGFR inhibitor
M Pichler, E Winter, A L Ressa, T Bauernhofer, A Gerger, T Kiesslich, S Lax, H Samonigg, G Hoefler
- 204** Changing frequency of equivocal HER-2/neu scores and factors predictive of negative HER 2/neu fluorescent in situ hybridisation in invasive carcinomas of the breast
F Boulos, C G Farra, E M S Aldin, C Masaad, Y Hassoun, F Fedda, H Doumiai, A N Tawil, Z Nasser, Z Nahleh, A Tfyayli
- 210** Angiomatoid fibrous histiocytoma: clinicopathological and molecular characterisation with emphasis on variant histomorphology
Y-C Kao, J Lan, H-C Tai, C-F Li, K-W Liu, J-W Tsai, F-M Fang, S-C Yu, H-Y Huang
- 216** S100A4 expression is a prognostic indicator in small intestine adenocarcinoma
J Roh, S Knight, J-Y Chung, S-H Eo, M Goggins, J Kim, H Cho, E Yu, S-M Hong
- 222** The prognostic value of Ki67 in systemically untreated patients with node-negative breast cancer
N Pathmanathan, R L Balleine, U W Jayasinghe, K L Bilinski, P J Provan, K Byth, A M Bilous, E L Salisbury, J Boyages
- 229** Epithelial–mesenchymal transition phenotypes are associated with patient survival in intrahepatic cholangiocarcinoma
M J Gu, J H Choi
- 235** p53 and hepatoma-derived growth factor expression and their clinicopathological association with Ewing family tumour
Y Yang, T Zhen, F Zhang, S Dai, L Kang, Y Liang, L Xue, A Han
- 243** Sentinel lymph nodes with isolated tumour cells and micrometastases in breast cancer: clinical relevance and prognostic significance
S S Ahmed, A A Thike, J Iqbal, W S Yong, B Tan, P Madhukumar, K W Ong, G H Ho, C Y Wong, P H Tan

March 2014 Volume 67 Issue 3

- 251** Cross-sectional study: CagA-positive *Helicobacter pylori* infection, acute coronary artery disease and systemic levels of B-type natriuretic peptide
N Figura, A Palazzuoli, D Vaira, M Campagna, E Moretti, F Iacoponi, N Giordano, S Clemente, R Nuti, A Ponzetto
- 258** Broad fibrovascular cores may not be an exclusively benign feature in papillary lesions of the breast: a cautionary note
R Yamaguchi, M Tanaka, G M Tse, M Yamaguchi, H Terasaki, Y Nomura, M Takenaka, Y Naito, J Akiba, H Yano
- 263** Four cases of solitary fibrous tumour of the eye and orbit: one with sarcomatous transformation after radiotherapy and one in a 5-year-old child's eyelid
S Blandamura, R Alaggio, G Betini, V Guzzardo, E Valentini, A Bedogni
- 268** Does the width of the surgical margin of safety or premalignant dermatoses at the negative surgical margin affect outcome in surgically treated penile cancer?
S Gunia, S Koch, A Jain, M May

Short reports

- 272** The value of archival tissue blocks in understanding breast cancer biology
T Dowsett, E Verghese, S Pollock, J Pollard, J Heads, A Hanby, V Speirs
- 276** Expression of thymoproteasome subunit $\beta 5t$ in type AB thymoma
Y Yamada, U Tomaru, A Ishizu, T Kiuchi, M Kasahara, Y Matsuno
- 279** An intravascular large B-cell lymphoma with a t(3;14)(q27;q32) translocation
J Cui, Q Liu, Y Cheng, S Chen, Q Sun

PostScript

- 283** Correspondence
- 287** Poem
- 288** Correction