

Journal of Clinical Pathology



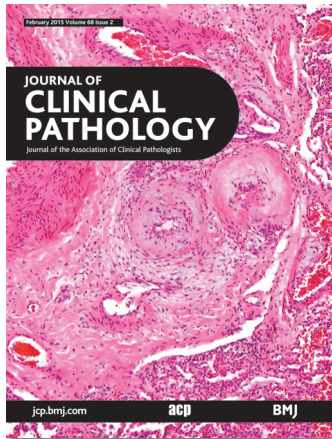

Cover legend: Plexiform lesion in pulmonary hypertension. See page 108

Contents

Best practice

- 93 Updated UK Recommendations for HER2 assessment in breast cancer *E A Rakha, S E Pinder, J M S Bartlett, M Ibrahim, J Starczynski, P J Carder, E Provenzano, A Hanby, S Hales, A H S Lee, I O Ellis, On behalf of the National Coordinating Committee for Breast Pathology*

Review

- 100 Diffuse lung disease of infancy: a pattern-based, algorithmic approach to histological diagnosis *J E Armes, W Mifsud, M Ashworth*

Original articles

- 111 Variation in pre-PCR processing of FFPE samples leads to discrepancies in *BRAF* and *EGFR* mutation detection: a diagnostic RING trial *J R Kapp, T Diss, J Spicer, M Gandy, I Schrijver, L J Jennings, M M Li, G J Tsongalis, D G de Castro, J A Bridge, A Wallace, J L Deignan, S Hing, R Butler, E Verghese, G J Latham, R A Hamoudi*
- 119 Diffuse decidual leucocytoclastic necrosis and NK cell aggregates: two distinct features of miscarriage *J Y Lee, E N Kim, J-S Hong, J-Y Shim, D Hwang, K C Kim, JungBok Lee, C J Kim*
- 125 ERG expression in chondrogenic bone and soft tissue tumours *W Shon, A L Folpe, K J Fritchie*
- 130 KIT genetic alterations in anorectal melanomas *R Santi, L Simi, R Fucci, M Paglierani, M Pepi, P Pinzani, B Merelli, M Santucci, G Boti, C Urso, D Massi*
- 135 Type-specific HPV prevalence in invasive cervical cancer in the UK prior to national HPV immunisation programme: baseline for monitoring the effects of immunisation *D Mesher, K Cuschieri, S Hibbits, J Jamison, A Sargent, K G Pollock, N Powell, R Wilson, F McCall, A Fiander, K Soldan*

February 2015 Volume 68 Issue 2

- 141 Canals of Hering loss relates to the progression of the histological stages of primary biliary cirrhosis *Y Kakuda, K Harada, Y Nakanuma*
- 148 Serum free light chains in patients with HIV infection: their association with markers of disease severity and antiretroviral use *A E Zemlin, H Ipp, M A Rensburg, J J Germishuys, M M Esser, M Olivier, R T Erasmus*
- 154 Clinical utility of simple non-invasive liver fibrosis indices for predicting hepatocellular carcinoma (HCC) among Egyptian patients *I A Abdelgawad*
- 161 The value of the white precursor cell channel (WPC) on the Sysmex XN-1000 analyser in a specialist paediatric hospital *A S Jones, H Taylor, R Liesner, S J Machin, C J Briggs*

Short report

- 166 Application of tissue mesodissection to molecular cancer diagnostics *D Krizman, N Adey, R Parry*

PostScript

- 170 Correspondence
- 173 Correction

Receive regular table of contents by email. Register using this QR code.



This article has been chosen by the Editor to be of special interest or importance and is freely available online.



Articles carrying the Unlocked Logo are freely available online under the BMJ Journals unlocked scheme. See <http://jcp.bmj.com/info/unlocked.dtl>

C O P E COMMITTEE ON PUBLICATION ETHICS

This journal is a member of and subscribes to the principles of the Committee on Publication Ethics www.publicationethics.org



When you have finished with this please recycle it

MCQs The online version of this article contains multiple choice questions hosted on BMJ Learning.