

Journal of Clinical Pathology



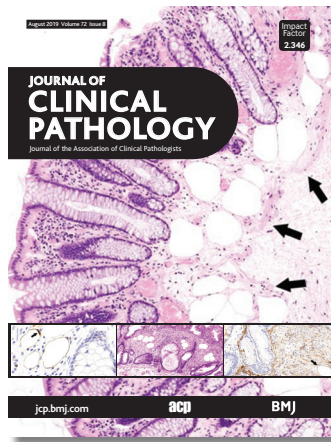

Cover legend: Intramucosal fat in large bowel polyps.

Contents

Review

- 513** Circular PVT1: an oncogenic non-coding RNA with emerging clinical importance
J Adhikary, S Chakraborty, S Dalal, S Basu, A Dey, A Ghosh

Original articles

- 520** Abnormal red blood cell morphological changes in thalassaemia associated with iron overload and oxidative stress
P Chaichompoo, A Qillah, P Sirankapracha, J Kaewchuchuen, P Rimthong, K Paiboonsukwong, S Fucharoen, S Svasti, S Worawichawong
- 525** Constant expression of somatostatin receptor 2a in minute pulmonary meningothelial-like nodules
L L Tao, Y Chen, Q Huang, J Yong, S Yan, Y Huang
- 529** Use of cholesterol and soluble tumour markers CEA and syndecan-2 in pleural effusions in cases of inconclusive cytology
M Gulyas, J Fillinger, A D Kaposi, M Molnar
- 536** TdT expression in germ cell tumours: a possible immunohistochemical cross-reaction and diagnostic pitfall
M Jaconi, F Magni, F Raimondo, M Ponzoni, C Chinello, A Smith, I Piga, N Fusco, C Di Bella, F Pagni
- 542** Prognostic impact of p16 and PD-L1 expression in patients with oropharyngeal squamous cell carcinoma receiving a definitive treatment
F Sato, T Ono, A Kawahara, T Kawaguchi, H Tanaka, K Shimamatsu, T Kakuma, J Akiba, H Umeno, H Yano

August 2019 Volume 72 Issue 8

- 550** Clinicopathological characteristics of ypT0N0 urothelial carcinoma following neoadjuvant chemotherapy and cystectomy
M J Magers, H Z Kaimakliotis, M P Barboza, E Bandali, N Adra, M O Koch, L Cheng
- 554** First reported detection of biofilm formation by *Campylobacter fetus* during investigation of a case of prosthetic valve endocarditis
C Lynch, J A O'Connor, D O'Brien, C Vaughan, D Bolton, A Coffey, B Lucey
- Short reports**
- 558** First evidence of a paediatric patient with Cornelia de Lange syndrome with acute lymphoblastic leukaemia
G Fazio, V Massa, A Grioni, V Bystry, S Rigamonti, C Saitta, M Galbiati, C Rizzari, C Consarino, A Biondi, A Selicorni, G Cazzaniga
- 562** Intramucosal fat is uncommon in large bowel polyps but raises three differential diagnoses
N A C S Wong, O O'Mahony

Virtual case of the month

- 567** Fish scale crystals: an under-recognised cause of intestinal necrosis
J M A Bogaerts, J G van der Hoeven, E E A Arts, B M van der Kolle, L A Brosens

PostScript

- 569** What are the appropriate reference limits for the diagnosis of hypophosphataemia in paediatric patients?
J G Tan, R F Vasanwala, F Yap, N Lek, C K M Ho



This article has been chosen by the Editor to be of special interest or importance and is freely available online.



Articles carrying the Unlocked Logo are freely available online under the BMJ Journals unlocked scheme.

See <http://authors.bmj.com/open-access/>



Member since 2008

This journal is a member of and subscribes to the principles of the Committee on Publication Ethics

www.publicationethics.org



When you have finished with this please recycle it

MCQs The online version of this article contains multiple choice questions hosted on BMJ Learning.