1 Supplemental file Tabasaran et al. PAX6 in ependymoma.

2

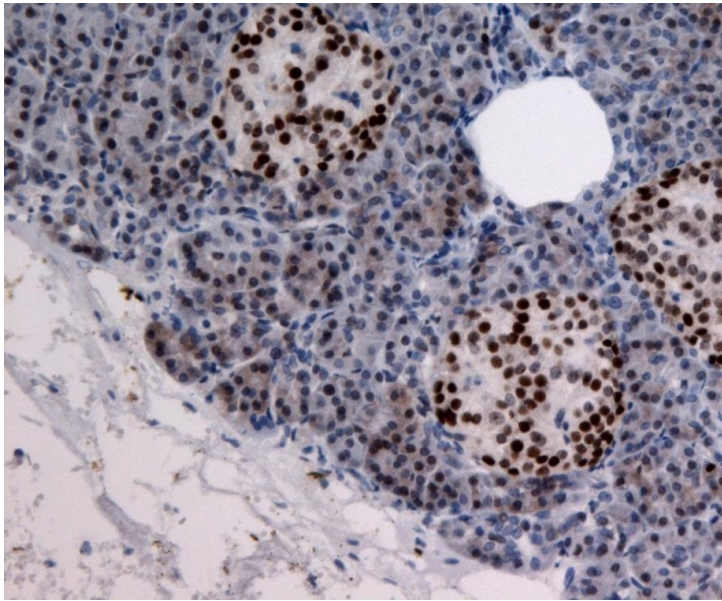

3

4 Figure 1: Immunohistochemistry PAX6: Positive control: nuclear staining of pancreatic islets  
5 (brown).

6

7



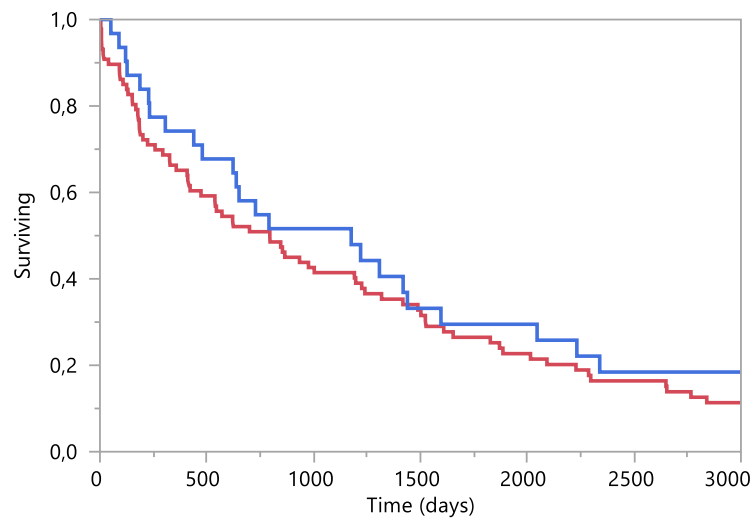

8

9

10 Figure 2A: Kaplan-Meier analysis for Ependymomas separated by histological grade (red:  
11 WHO grade II, n=87; blue: WHO grade III, n=32 (Log-rang: p=0.2399)).

12

2



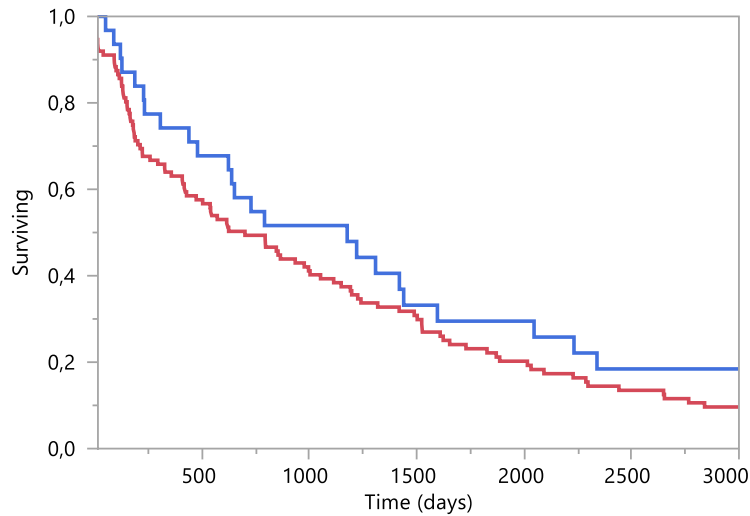

13  
14  
15  
16  
17  
18  
19  
20

Figure 2B: Kaplan-Meier analysis for Ependymomas separated by histological grade including myxopapillary ependymomas as grade II tumors (red: WHO grade II, n=112; blue: WHO grade III, n=32 (Log-rang: p=0.1243).



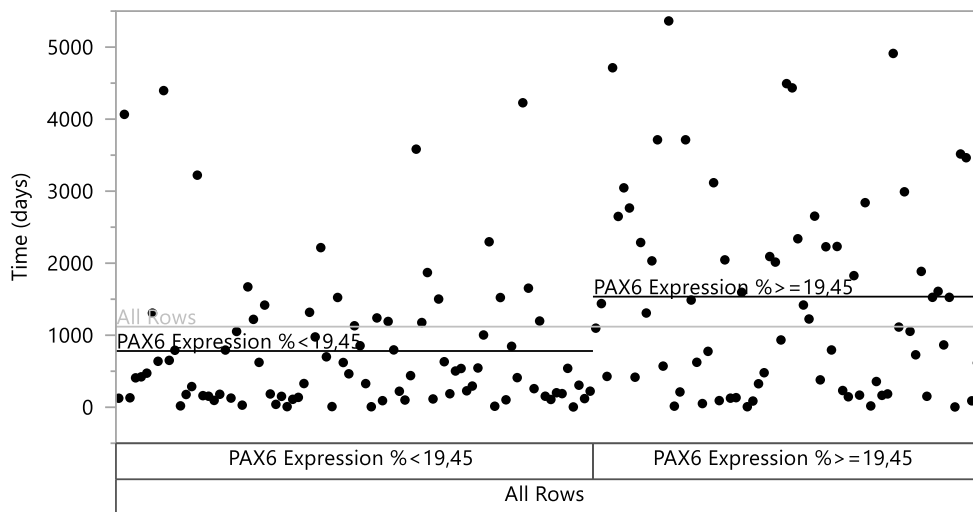

21  
22  
23  
24  
25

Figure 3: Classification and Regression Tree (CART) analysis for PAX6 expression and survival (time in days) as variable (left: PAX6 <19.45, n=76, mean: 718 days; right: PAX6 >=19.45, n=68, mean: 1603 days)

